

Seborrheic Keratoses Brown Warts, Basal Cell Papillomas, Seborrheic Keratosis Have you discovered brown, black, or tan warty-like scaly bumps on your skin? Opportunities are, you could be handling seborrheic keratosis, an usual noncancerous skin lesion. These growths can show up on numerous components of your body, such as the upper body, back, or scalp. Seborrheic keratoses are dark skin growths that shows up in adulthood. It likewise may appear like a barnacle connected to a ship. In any case, SKs tend to have that stuck-on-the-skin look. Some patients ask their skin doctor to remove SKs that are large, inflamed by clothes or fashion jewelry, or taken into consideration unsightly. Contact your insurer before asking your skin specialist to get rid of an SK, as this may be taken into consideration an optional cosmetic treatment that is not covered by your carrier. Nevertheless, if you observe quick adjustments in number or look, it's best to seek advice from a dermatologist. No, seborrheic keratoses are benign and not hazardous. However, they can in some cases be mistaken for more significant conditions, so it is necessary to obtain them checked by a dermatology provider. Treatment-induced loss of pigmentation is a specific issue for dark-skinned individuals. There is no easy way to remove multiple lesions on a single celebration.

Conditions Dealt With

The look of seborrheic keratoses can vary widely. One of the most typical appearance is rough, with a bumpy, rough surface that falls apart quickly. They normally look like they have actually been stuck onto the skin.

Just how to prevent seborrheic keratosis from creating?

There is no recognized means to avoid seborrheic keratoses, as they tend to enhance with <https://lipofreeze2u.co.uk/> age and may be genetic. Normal skin checks can assist monitor any kind of new developments.

Skin Cancer Security

To find out more, contact our workplace today to arrange your examination. Seborrheic Keratoses start as hardly elevated, somewhat rough, tiny plaques on the skin surface that may be either colored or not colored. Gradually, these turn into increased, warty plaques that appear as if "stuck on" to the skin surface, and are darkly pigmented and even black in darker people. These later growths might be anywhere from 1 to 6 centimeters, and hardly ever may be scratchy or tender. It might be difficult to tell whether the development is a keratosis, a mole, an excrescence, or skin cancer. Dermoscopy typically shows a disordered framework in a seborrheic keratosis, as is additionally real for skin cancer. Our board-certified skin specialists & PA-Cs are committed to finding and dealing with skin cancers. Although it prevails, exact info regarding acne can be limited. After removing the seborrheic keratosis, your doctor might execute a biopsy on it to check for skin cancer. People that have yet to reach their 50s are much less likely to develop seborrheic keratosis than those who more than that age range. Nonetheless, the early stages of the development can start showing up earlier. Those that have parents or grandparents with seborrheic keratosis are extra likely to get them when they are older.

- A lot of SKs appear on the chest, back, scalp, face and neck.
- While some are tiny, others enlarge than 3 cm in size.
- A seborrheic keratosis is a skin growth that frequently appears like a mole, verruca, or skin cancer cells.
- Seborrheic keratoses are skin developments that might look worrisome but are noncancerous, not infectious, and do not cause any type of injury.
- Some SKs gauge a portion of an inch; others are larger than a half-dollar.

- This too much production can result in the development of seborrheic keratoses lesions.

Analyze Developments That Appear Like Cancer Cells For Bryn Mawr, Newtown Square, Philadelphia, And The Main Line

This web site is not intended for homeowners of New Mexico. Seborrheic keratoses can itch, hemorrhage easily, or come to be red and aggravated when clothes rubs them.



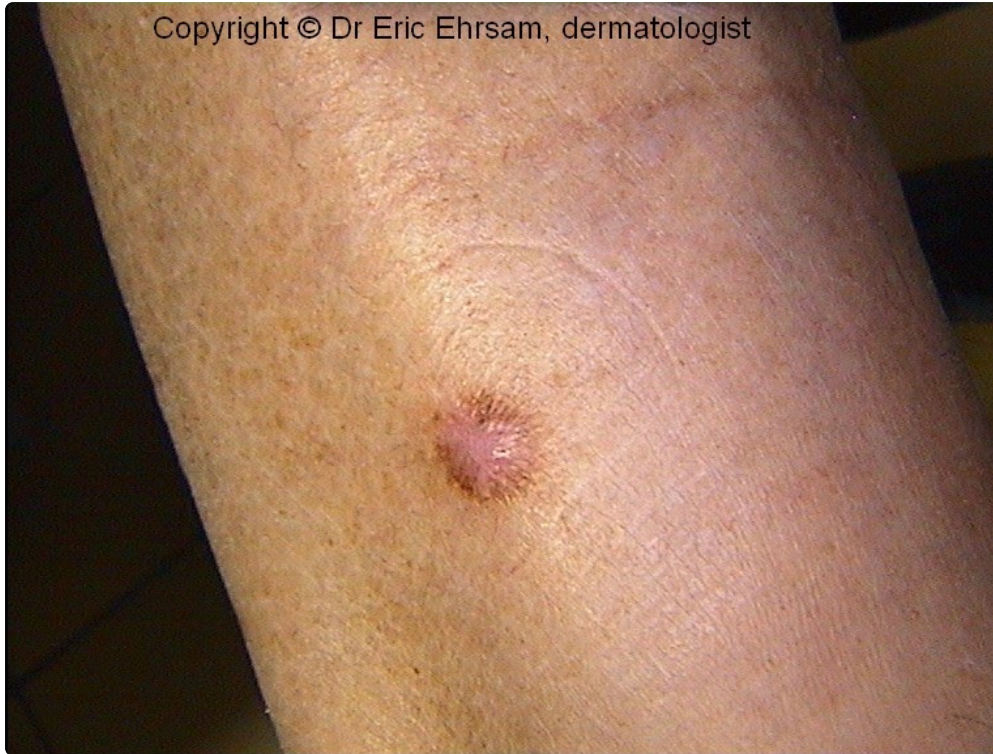

DIFFERENCES BETWEEN MOLES, WARTS AND SKIN TAGS

